

Journal of Advances in Medical and Pharmaceutical Sciences

Volume 25, Issue 5, Page 24-29, 2023; Article no.JAMPS.102050 ISSN: 2394-1111

Effects of *Cucumis sativus* Extract on the Histomorphology of the Ovaries and Hormonal Profile of Adult Female Wistar Rats

E. C. Okafor ^{a*}, G. U. Ndukwe ^b, F. C. Akpuaka ^b and H. K. Okechukwu ^b

^a Anatomy Department, Nnamdi Azikiwe University, Awka, Nigeria. ^b Anatomy Department, Abia State University, Uturu, Nigeria.

Authors' contributions

This work was carried out in collaboration among all authors. Author ECO designed the study and wrote the first and final draft of the manuscript. Author FCA designed the protocol while authors GUN and HKO managed the analyses and literature searches. All authors read and approved the final manuscript.

Article Information

DOI: 10.9734/JAMPS/2023/v25i5618

Open Peer Review History:

This journal follows the Advanced Open Peer Review policy. Identity of the Reviewers, Editor(s) and additional Reviewers, peer review comments, different versions of the manuscript, comments of the editors, etc are available here: <u>https://www.sdiarticle5.com/review-history/102050</u>

Original Research Article

Received: 28/04/2023 Accepted: 30/06/2023 Published: 19/07/2023

ABSTRACT

Background: Drugs of plant origin have served through the ages as the mainstay in treating diseases and preserving human health. The cucumber is one of the plants that have nutritional values.

Aim: This study was conducted to investigate the effect of *Cucumis sativus* extract on the ovaries and sex hormones of adult female Wistar rats.

Study Design and Methodology: Sixteen Wistar rats weighing 180-200g were divided into four groups (A-D) of four animals each. Group A (control) received only distilled water and feed, Group

^{*}Corresponding author: E-mail: ech.okafor@unizik.edu.ng;

J. Adv. Med. Pharm. Sci., vol. 25, no. 5, pp. 24-29, 2023

Okafor et al.; J. Adv. Med. Pharm. Sci., vol. 25, no. 5, pp. 24-29, 2023; Article no. JAMPS. 102050

B received 250 mg/kg body weight of cucumber fruit extract, Group C received 400 mg/kg body weight of cucumber fruit extract, and Group D received 1200 mg/kg body weight of cucumber fruit extract. All the treatments were given orally daily for twenty-one days. The animals were sacrificed by cervical dislocation and dissected; the ovaries were harvested and fixed in 10% formal saline for histological studies, while blood was collected for hormonal analysis. **Results:** There was a significant increase (p<0.05) in the FSH level of group B only when compared to the control groups while a non-significant decrease in the estradiol level in all the treatment groups compared to the control. Histopathological studies show little distortion in the

histomorphology of the ovaries in groups C and D. **Conclusion:** *Cucumis sativus* extract, when consumed in large amount, has deleterious effects on the female reproductive system.

Keywords: Cucumis sativus; follicle-stimulating hormone; estradiol; ovary; histomorphology.

1. INTRODUCTION

"Plants have been used medicinal as materials for thousands of years and remain relevant as a natural source of active compounds for the treatments of human diseases" [1]. "Many medicinal plants are used to treat various reproductive function ailments, such as female infertility а public health concern in sub-Saharan African countries" [2]. "Cucumber (Cucumis sativus L) is a widely cultivated plant in the gourd family, Cucurbitaceae. It is thought to be one of the oldest vegetables cultivated by man, with historical records dating back five (5) millennia" [3]. "The crop is the fourth most important vegetable after tomato, cabbage, and onion in Asia" [4].

"Reproductive toxicity overwhelmingly is becoming identified as an important part of overall toxicology. Conventional combined oral pills are usually associated with numerous adverse effects, necessitating indigenous drugs. The use of plants for medicinal and mythological purposes and for solving problems related to ill health has been practiced in the African and other societies for centuries" [5]. Experts claim that cucumbers contain nutrients that help in male and female fertility [6]. Cucumbers contain citrulline, which helps to boost fertility in males and females. Citrulline induces blood flow into the penis, which is a way to heal erectile dysfunction in males and increases the number of egg production in females during ovulation [7]. This study investigates the effects Cucumis sativus of extract administration on the histomorphology of the ovaries and the sex hormones of adult female Wistar rats.

2. MATERIALS AND METHODS

2.1 Location and Duration of the Study

This study was conducted in Human Anatomy Department, Abia State University, Abia State, Nigeria. The rats were made to acclimate two weeks, after which the test substance was administered for 28 days; the entire experiment lasted for five weeks.

2.2 Preparation of the Extract

Fresh Cucumis sativus (cucumber) fruits were obtained from Nkwo Market in Nnewi, Anambra State of Nigeria. The fruits were properly washed, and sliced. The seeds were discarded and the greenish part of the fruit was air-dried and ground with a laboratory blender. The airdried, and ground Cucumis sativus was sifted with a one mm² sieve to increase extraction efficiency. After that, about 100g was weighed, then submerged in 1000ml of distilled water and extracted using an inverter condenser on a 70°C water bath for two hours. After that, the extract was filtered using Whatman filter paper No. 1. Then the solvent was removed using a rotary evaporator after setting it at a temperature of 40°C and a pressure of 40 and 140 revolutions per minute until the weight became constant and the extracts condensed [8]. The extract weight was determined by calculating the difference between the weight of the vessel before and after evaporation. The extract was stored in opaque glass bottles at 4°C until the doses were made.

2.3 Experimental Design

They were divided into four groups (A to D) and housed in 4 standard cages. The weight of each

rat was measured using an analytical weighing balance. They were fed with rat chow and water ad libitum two weeks and were left to acclimatize with their new environment before the experiment began.

Group A-(Control) received only water and chow daily for three weeks

Group B received *Cucumis sativus* extract 250 mg/kg (0.4ml) body weight daily for three weeks Group C received *Cucumis sativus* extract 400 mg/kg (0.8ml) body weight daily for three weeks Group D received *Cucumis sativus* extract 1200 mg/kg (2.4ml) body weight daily for three weeks

All administration was done with cannula and syringes orally.

2.4 Extraction of the Organs and Collection of Samples

The rats were sacrificed by cervical dislocation after 28 days of administration. The ovaries were then harvested, weighed, and fixed in 10% formal saline to maintain normal physiological conditions for their histological processing while blood was collected for hormonal analysis.

2.5 Histological Analysis

The ovaries of the experimental rats were removed and preserved in labeled bottles containing 10% formal saline. These were allowed to stand for 72 hours to achieve good tissue penetration and effective fixation before being placed in ascending grades of ethanol for dehydration. First, they were treated with two changes of 70% ethanol each, lasting for one hour, followed by 95% ethanol and then absolute alcohol for the same duration. Following dehydration, tissues were cleared in three

changes of xylene, each lasting for fifteen minutes. Impregnation in molten paraffin wax at 58°C was carried out overnight, and the following morning, the tissues were embedded in wax to form blocks. These tissue blocks were trimmed and sectioned at 5μ thickness using a rotary microtome. The sections were floated in warm water (28°C) and then taken up on aluminized glass slides. They were air-dried and stained using the H&E. They were dewaxed in xylene for 2 minutes per 2 changes. Xylene was cleared in 95% alcohol for another minute. The section was washed well in running tap water for 15 minutes, differentiated in 1% alcohol for 5-10 seconds and the section turned blue. They were after that, counter-stained with 1% alcohol ascending grades of alcohol, Eosin, for 1 minute. Followed by rapid dehydration through ascending grades of alcohol: cleared in xylene: and mounted with DPX mountant. Stained sections were viewed under a light microscope, and a photomicrograph of the stained tissue was taken.

2.6 Statistical Analysis

The statistical analysis of this research was done using ANOVA and student's t-test of SPSS version 23 software package and $P \leq 0.5$ was considered as the level of significance.

3. RESULTS

The FSH level of the control group averaged 5.60 ± 0.00 ; that of group B was 6.85 ± 0.07 ; that of group C was 6.00 ± 0.14 ; and that of group D was 6.00 ± 0.28 . According to the PostHoc results, compared with the control group, the FSH of the low dose group was significantly higher (p=0.002). The medium-dose group was insignificantly higher (p=0.069). The high dose was also insignificantly higher (p=0.069).

Table 1. Comparison of follicle stimulating hormone (FSH) and estradiol on female Wistar rats

		Mean ±STD	Р
FSH (ng/ml)	Control	5.60±0.00	
	Group B	6.85±0.07	0.002*
	Group C	6.00±0.14	0.069
	Group D	6.00±0.28	0.069
Estradiol (ng/ml)	Control	26.5±3.53	
	Group B	21±4.24	0.145
	Group C	19.5±2.12	0.083
	Group D	20±1.41	0.099

*P<0.05 means significant. The above data was analyzed using One Way Anova and PostHoc LSD

Okafor et al.; J. Adv. Med. Pharm. Sci., vol. 25, no. 5, pp. 24-29, 2023; Article no.JAMPS.102050

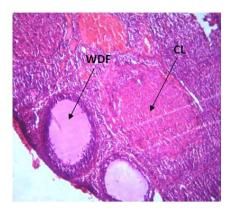

Fig. 1. Photomicrograph of group A (Control) section of ovary (x400)(H/E) shows normal ovarian tissue with large corpus luteum (CL) and well-developing follicles (WDF)

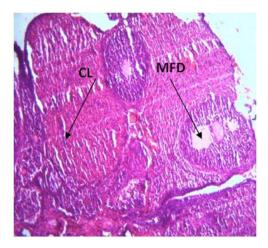

Fig. 2. Photomicrograph of group B section of ovary administered with low dose of cucumber (x400)(H&E) shows moderate increase in the follicular development(MFD) and corpus luteum (CL) that appear normal

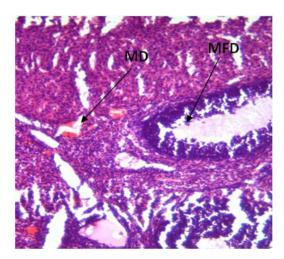

Fig. 3. Photomicrograph of group C section of ovary administered with mild dose of cucumber (x400)(H&E) shows a mild increase in the follicular development (MFD) and moderate distortion of the architecture

Okafor et al.; J. Adv. Med. Pharm. Sci., vol. 25, no. 5, pp. 24-29, 2023; Article no. JAMPS. 102050

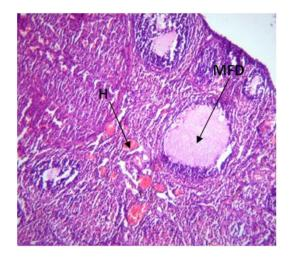

Fig. 4. Photomicrograph of group D section of ovary administered with a high dose of cucumber (x400)(H&E) shows a moderate increase in the follicular development (MFD) and mild areas of hemorrhage (H) otherwise normal

The estradiol level of the control group averaged 26.5 ± 3.53 ; that of group B was 21 ± 4.24 ; that of group C was 19.5 ± 2.12 ; and that of group D was 20 ± 1.41 . According to the PostHoc results, compared with the control group, the estradiol of the low-dose group was insignificantly lower (p=0.145), that of medium-dose group was insignificantly lower (p=0.083), and that of the high dose was also insignificantly lower (p=0.099).

4. DISCUSSION

"Evidence abounds that plant derivatives have therapeutic potential against vast human, animal, and plant diseases and thus, plants have become indispensable to human and animal existence" [9]. "Consisting mostly of water and important electrolytes, cucumber was shown to lower stress, and fight against the aging process, has a cleansing action within the body by removing accumulated pockets of waste materials and chemical toxins and has good antioxidant activity source" (Kaur, 2010).

This study used 16 adult female Wistar rats as working models to test the effect of cucumber fruit extract on the ovaries and sex hormones. Result from Table 1 shows that *Cucumis sativus* administration causes a significant increase in the follicle-stimulating hormone level in group B and a non-significant increase in groups C and D when compared to the control. In the estradiol level, there was a non-significant decrease in the hormone level in all the treatment groups compared to the control group. These differences in action can be attributed to the estrus cycle of the female Wistar rats as each cycle affects the hormone level in the rats corresponding to the cycle or phase. *Cucumis sativus* has been shown to have numerous beneficial active phytochemicals, including alkaloids, flavonoids, tannins, phlorotannins, steroids, saponins, and phytonutrients such as Vitamin C [10-12].

Histopathological examination of the ovaries shows a mild increase in the follicular development with corpus luteum that appears normal. This is due to the protective effects of *Cucumis sativus*, which is rich in phytonutrients and free radical scavenging properties and agrees with the findings of Obeten et al. [13], Soliman et al. [14], Andreia et al. [15], and Kumar et al. [16].

5. CONCLUSION

This study indicates the near-toxic effects of *Cucumis sativus*. It shows that it has beneficial effects on the female reproductive organs and hormones when consumed appropriately but disastrous when consumed in large amounts.

CONSENT

It is not applicable.

ETHICAL APPROVAL

Ethical approval was obtained from the Ethical Committee, Faculty of Basic Medical Science, Abia State University, Uturu Abia State.

COMPETING INTERESTS

Authors have declared that no competing interests exist.

REFERENCES

- Cragg GM, Newman DJ. Natural products: A continuing source of novel drug leads. Biochem Biophys Res Commun. 2013; 1830(6):3670-3695
- Lienou LL, Telefo PB, Bayala BR, Yemele MD, Lemfack MC, Mouokeu C, Goka CS, Tagne SR, Moundipa FP. Ethnopharmacological survey of plant used for treatment of female infertility in Baham, Cameroon. J Ethnopharmacol. 2010;136: 178-187.
- 3. Gusmini G, Wehner T. Fifty-five years of yield improvement for cucumber, melon, and watermelon in the United States. *HortTechnology*. 2008;18:9-12.
- 4. Wilcox GI, Offor US and Omojola JT. Profitability of cucumber (Cucumis sativa L) production in Tai Local Government Area of Rivers State, Nigeria. JABE. 2015;2(3):1-6.
- Mohammed A, Ibrahim MA, Islam MS. African medicinal plants with antidiabetic potentials: A review. Planta Med. 2014;80: 354–377.
- Grubben GJH, Denton OA. Plant Resources of Tropical Africa 2 Vegetables, Leiden, Wageningen, Backhuys Publishers, Netherlands. 2004;48-57.
- 7. Patil K., Kandhare A., Bhise D. Effect of aqueous extract of *Cucumis sativus* Linn. fruit in ulcerative colitis in laboratory animals. *Asian Pac J Trop Biomed*. 2012;S962-S969.
- Sultana B, Anwar F and Ashraf M. Effect of extraction solvent/technique on the antioxidant activity of selected medicinal plant extracts. Molecules. 2009;14(6): 2167-80.

- Ogbonnia S, Adekunle AA, Bosa MK and Enwuru VN. Evaluation of acute and subacute toxicity of Alstonia congenesis Engler (Apocynaceae) bark and Xylopia aethiopica (Dunal) A. Rich (Annonaceae) fruits mixtures used in the treatment of diabetes. *AJB*. 2008;7(6):701-705.
- 10. Gupta S, Prakash J (2009). Studies on Indian green leafy vegetables for their antioxidant activity. Plant Foods and Human Nutrition. 2009;64:39-45.
- Agte VV, Tarwadi KV, Mngale S, Chiplonkar SA. Potential of indigenous green vegetables as natural sources of fortification of eight micronutrients. Journal of Food Composition and Analysis. 2000;13:885-91.
- Ofoego UC, Nweke EO, Nzube OM. Ameliorative Effect of Ethanolic Extract of *Cucumis sativus* (Cucumber) Pulp on Alloxan Induced Kidney Toxicity in Male Adult Wistar Rats. Journal of Natural Sciences Research. 2019;9(4):12-22.
- Obeten KE, Fischer VA, Jennifer UO, Bonaventure A. Ovarian profile of wistar rats treated with theobroma cacao extract. Anatomy Journal of Africa. 2019;8(2): 1570 – 1576.
- Soliman MM, Baiomy AA, Yassin MH. Molecular and histopathological study on the ameliorative effects of curcumin against lead acetate-induced hepatoxicity and nephrototoxicity in Wistar rats. Biological Trace Element Research. 2015; 167(1):91-102.
- Andréia AS, Anacharis B, Adelar B, Gomes da Costa S, Eloá AK, Cristina GM, Rosane MP. Hepatoprotective effects of mushrooms. *Molecules*; 2013;18: 7609-7630.
- Kumar D, Kumar S, Singh J, Rashlimi N, Vashistha BD, Singh N. Free radical scavenging and analgesic activities of *Cucumis sativus* L. fruit extract. *Journal of Young Pharmacist.* 2010;2(4):365-368.

© 2023 Okafor et al.; This is an Open Access article distributed under the terms of the Creative Commons Attribution License (http://creativecommons.org/licenses/by/4.0), which permits unrestricted use, distribution, and reproduction in any medium, provided the original work is properly cited.

Peer-review history: The peer review history for this paper can be accessed here: https://www.sdiarticle5.com/review-history/102050