

Journal of Advances in Medical and Pharmaceutical Sciences

23(10): 1-5, 2021; Article no.JAMPS.76085

ISSN: 2394-1111

A Case of Pseudopregnancy in a Bitch

C. S. Ukwueze a* and K. A. Raheem b

^a Department of Veterinary Medicine, Michael Okpara University of Agriculture, Umudike, Nigeria.

^b Department of Theriogenology, Michael Okpara University of Agriculture, Umudike, Nigeria.

Authors' contributions

This work was carried out in collaboration between both authors. Both authors read and approved the final manuscript.

Article Information

DOI: 10.9734/JAMPS/2021/v23i1030261

Editor(s):

(1) Dr. Erich Cosmi, University of Padua, Italy.

(2) Prof. Nissar Darmani, Western University of Health Sciences, USA.

Reviewers:

(1) Zubair Ahmad Akhoon, SKUAST, India.

(2) DuangjaiBoonkusol, RajabhatThepsatri University, Thailand.

(3) Basil A. Abbas, University of Basrah, Iraq.

(4) Timothy Hammond, Duke University, USA.

(5) Abyadul Fitriyah, The University of NahdlatulWathanMataram, Indonesia. Complete Peer review History, details of the editor(s), Reviewers and additional Reviewers are available in this link: https://www.sdiarticle5.com/review-history/76085

Case Study

Received 10 September 2021 Accepted 20 November 2021 Published 16 December 2021

ABSTRACT

A case of pseudopregnacy was presented to Veterinary Teaching Hospital, Michael Okpara University of Agriculture Umudike, Nigeria. Eighteen (18) months old bitch weighing 15kg was presentedclinical signs suspected to be pseudopregnacy, which was observed four weeks after the bitch came on heat (estrus). The clinical signs observed were restlessness, anorexia, aggression, nesting behaviour and licking of mammary gland. On clinical examination it was observed that bitch had enlarged mammary glands and milk secretion. The physiological parameters were found to be within the normal range. Abdominal palpation, ultrasonography and vagina cytology were carried out to confirm pregnancy. Due to absence of foetuses on abdominal palpation and ultrasonography and presence of scanty epithelial cells in vaginal cytology, it was confirmed and concluded to be a case of pseudopregnancy. Causes, treatment and other associated factors with pseudopregnancy were further discussed.

Keywords: Pseudopregnancy; ultrasonography; vagina cytology; estrus; bitch.

^{*}Corresponding author: E-mail: ukwueze.chigozie@mouau.edu.ng;

1. INTRODUCTION

Pseudopregnancyis one of the most frequent clinical features observed in non-pregnant domestic bitch [1,2,3]. The female dog has several unique reproductive features comparison to other domestic and laboratory species [4]. The term pseudopregnancy was previously used to describe an abnormally long luteal phase of the estrus cycle observed in the rabbit. It is characterized by clinical signs similar to those seen in late pregnancy or the early postpartum period [5]. Pseudopregnancy mimics signs of parturition and lactation in the pregnant bitch. Clinical signs usually begin 6 to 12 weeks after estrus[6,7]. Different studies have reported a wide range of physical and behavioural changes in a pseudopregnant bitch such as restlessness. anorexia. decreased aggression, licking of the abdomen [8,9], nesting, mothering inanimate objects, adopting other bitches puppies [10,11], weight gain, mammary enlargement, milk secretion and sometimes abdominal contractions [6,4]. The differential diagnosis is pregnancy, which can out after signs of generally ruled pseudopregnancy are exhibited by abdominal palpation, ultrasonography or radiography [4].

The exact cause of pseudo-pregnancy is poorly understood, although it is normally suggested that certain hormonal changes might play an essential role in the development and maintenance of pseudopregnancy [12]. Exposure and decline of plasma progesterone, high plasma prolactin concentrations. increased sensitivity to prolactin, or the existence of molecular variants of prolactin with varying bioactivities has been linked with pseudopregnancy[13,14,15,16]. The incidence of pseudopregnancy in most breeds is estimated to be as high as 50-75% in certain breeds [17,18]. The incidence of pseudopregnancy has been reported in various part of the world [16, 19], with associated economic losses to dog owners and breeders. This case report therefore, presents a confirmed case of pseudo pregnancy in a bitch presented to Veterinary Teaching Hospital, Michael Okpara University of Agriculture, Umudike, Nigeria.

2. CASE HISTORY

Eighteen (18) months old bitch weighing 15kg was presented to Veterinary Teaching Hospital, Michael Okpara University of Agriculture, Umudike with a complaint of late pregnancy and

delayed whelping. The owner observed abnormal signs; weeks after the dog came on heat (estrus) which included restlessness. anorexia. aggression, nesting behaviour and licking of mammary gland. On clinical examination, it was observed that bitch had enlarged mammary and milk secretion. After expected gestation period, the bitch did not whelp and was presented to the clinic for examination and treatment. The physiological parameters were found to be within the normal range. Abdominal palpation, vaginal cytology and ultrasonography were carried out to confirm pregnancy status.

3. RESULTS AND DISCUSSION

Pseudopregnancy was suspected based on the history and clinical signs exhibited by the bitch [4]. The observed physical signs were weight gain, mammary enlargement, milk secretion and signs that mimics imminent parturition, which was previously reported [20,21]. In this study ultrasonography showed the absence of fetuses (Fig. 1). False pregnancy or pseudopregnancy is generally ruled out by abdominal palpation, ultrasonography and radiography [5,22]. Ultrasound is a common veterinary tool in the diagnosis of pregnancy among domestic and zoo animals.

Vaginal cytology also revealed that the animal has gone into anestrus phase of the estrous cycle as shown by the characteristic appearance of predominantly basal cells in the vaginal epithelium (Fig. 2). Anestrus is the final stage of estrous cycle which is mainly associated with squamous epithelial cells, such as intermediate or parabasal cells. There may be presence of some neutrophils with scanty or low cells [23]. Returning to anestrus phase of the estrous cycle without whelping is an evidence pseudopregnancy which was observed in this study.

Pseudopregnancy is typically self-limiting and treatment is not usually considered in mild cases with maternal behaviour highly mammary tumours [22,24]. Sex steroid therapy especially androgen that include testosterone and synthetic discouraged in the bitch. However, placing Elizabethancollars to prevent licking of the mammary glands is recommended as they are potential stimuli for lactation and hence, need to be avoided. Water removal overnight for 5 to 7 nightspromotes fluid conservation and also helps to terminate lactation [9].

In some cases of repeated episodes of pseudopregnancy with significant behavioural changes, mild tranquilization with non-phenothiazine drugs can be useful to prevent the development of androgen can suppress lactation. Side effects can include clitoris hypertrophy, other form of virilisation, and epiphora [6]. Prolactin-suppression therapy involving the use

of bromocriptine and carbergolin administered in high doses [25,26]. In bitches with repeated cases and not intended for breeding, ovariectomy or spaying, preferably done during anestrus phase is the only permanent solution [27,19]. Cases of false or pseudopregnancy are present in all breeds of dogs and has huge socio economic impacts on dog breeders and owners.

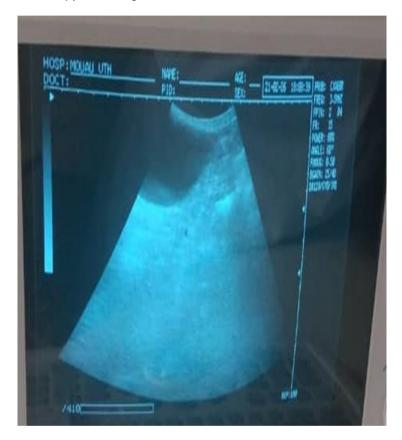

Fig. 1. Ultrasonography of pseudopregnant uterus of the bitch

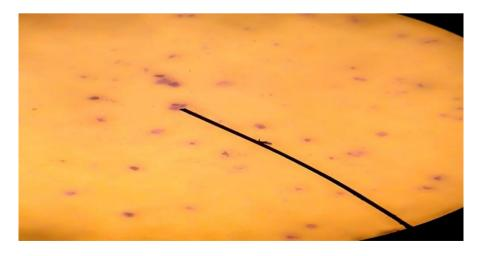

Fig. 2.Scanty distribution of vaginal epithelial cells (x 40 magnifications)

4. CONCLUSION

It is concluded that abdominal palpation, ultrasonography and vagina cytology were carried out to confirm pregnancy. Due to absence of foetuses detected via abdominal palpation and ultrasonography and presence of scanty epithelial cells in vaginal cytology, it was confirmed and concluded to be a case of pseudopregnancy.

CONSENT

It is not applicable.

ETHICAL APPROVAL

It is not applicable.

COMPETING INTERESTS

Authors have declared that no competing interests exist.

REFERENCES

- 1. Fatjo J, Ruiz-De-La-Torre JL, Manteca X. The epidemiology of behavioural problems in dogs and cats: a survey of veterinary practitioners. Animal Welfare-Potters Bar Wheathampstead. 2006:15:179
- 2. England GC, Heimendahl AV.BSAVA manual of canine and feline reproduction and neonatology 2nd edition. Cheltenham: British Small Animal Veterinary Association; 2010
- 3. Landsberg GM, Hunthausen WL, Ackerman LJ. Behavior problems of the dog and cat: Canine aggression. 3rd edition. Edinburgh: Elsevier Health Sciences. 2012;385–426.
- 4. Singh LK, Bhimte A, Pipelu W, Mishra GK, Patra MK. Canine pseudopregnancy and its treatment strategies. Journal of Entomology and Zoology Studies. 2018;6(3):1076-1078
- 5. Feldman EC, Nelson RW. Canine and Feline Endocrinology, Reproduction, 2nd edn. WB Saunders, Philadel-phia, USA; 1996.
- 6. Gobelb C, Cocannon PW, Vestegen, J. Canine pseudopregnancy: A Review. International Veterinary information service, USA;2001a.
- 7. Tsutsui T, Kirihara N, Hori T, Concannon PW. 2007. Plasma progesterone and prolactin concentrations in overtly

- pseudopregnant bitches: a clinical study. Theriogenology. 2007; 67:1032–1038.
- 8. Bevers MM., SchaefersOkkens AC. Pseudopregnancy in the dog. Tijdschriftvoordiergeneeskunde. 1991:116:700.
- 9. Gobello C, Concannon PW,VerstegenJ. Canine pseudopregnancy: A review. Recent advances in Small animal reproduction:2001b.
- Romagnol S. An Update on Pseudopregnancy. World small animal veterinary association world congress proceedings. Theriogenology, 2nd edn. WB Saunders, Philadelphia, USA. 2009;490-491
- Gobello C, Concannon PW, Verstegen J. Canine pseudopregnancy: A Review. Recent advances in Small animal reproduction. Edited by: Concannon PW, England G, Verstegen J, Ithaca, New York USA Retrieved: International Veterinary Information Services; 2011. (www.ivis.org).
- 12. Grunau B, Noltel, HoppenHO. Investigation on the treatment of pseudopregnancy in the bitch with the prolac-tin inhibitors metergoline and bromocryptine. TierarztlPrax. 1996; 24:149-155.
- England GCW, Complications of treating presumed pseudopregnancy in pregnant bitches. Veterinary Record, 1998;142:369– 71
- 14. Harvey MJ, Dale MJ, Lindley S, Waterston MM. A study of the aetiology of pseudopregnancy in the bitch and the effect of cabergoline therapy. Veterinary Record. 1999:144:433–436.
- 15. Lee WM, Kooistra HS, Mol, JA, Dieleman SJ, Schaefers-Okkens AC. Ovariectomy during the luteal phase influences secretion of prolactin, growth hormone, and insulin-like growth factor-I in the bitch. Theriogenology. 2006;66:484–490.
- Root AL, Parkin TM, Hutchison P, Warnes C, Yam PS. 2018. Canine pseudopregnancy: an evaluation of prevalence and current treatment protocols in the UK. Veterinary Research. 2018; 14:170
- Johnston SD. False pregnancy in the bitch, Current Veterinary Theriogenology 2nd ed. Philadelphia: WB Saunders Co; 1980; 623–624.
- Jöchle W. Prolactin in canine and feline reproduction. Reproduction Domestic Animal. 1997; 32:183–193

- Ndumari W, Se-embe AD, Oluwatosin A, Mhoh I H. Incidence of Clinical False Pregnancy among Breeds of Dogs at the Veterinary Teaching Hospital University of Agriculture Makurdi Benue State Nigeria. Current trends in biomedical Engineering and Biosciences.2019;18 (2):26-28.
- 20. Jochle W, Ballabio R, Disalle E. Inhibition of lactation in the Beagle bitch with the prolactin inhibitor cabergoline (FCE 21336): Dose response and aspects of long-term safety. Theriogenology. 1987;27(5):799-810
- Lawler DF, Johnston SD, Keltner DG, Ballam JM, Kealy RD, Bunte T, Lust G, Mantz SL, Nie, RL. American Journal Veterinary Research, 1999;60: 820-825.
- 22. Razzaque WAA, Husain K, Agarwal S, SudarshanKuma S. False pregnancy in bitch. Veterinary World, 2008;1(3): 92-95.

- 23. SharMa M, SharMa N. Vaginal Cytology: An Historical Perspective on its Diagnostic Use. Advances in Animal and Veterinary Sciences.. 2nd edition. Cheltenham: British Small Animal Veterinary Association. 2010;4(6): 283-288.
- 24. Verstegen JP, Onclin K, Silva LD, Concannon PW. Theriogenology. 1999; 51(3): 597-611.
- 25. Grunau B, Zarbehandlung Von prolakitinbeipseudograviditat der Hundin. Inaugural Dissertation. Tierarztliche Hochschule Hannover, Germany;1994.
- 26. Arbeiter K, Brass W, Balhbio R. Treatment of pseudopregnancy in bitch with cabergoline an ergolinederiotative. Journal of small animals practice. 1998;29(12): 781-788.
- 27. Allen W E. The current view on ethology and treatment. Journal of Small Animal Practices. 1986; 27: 419-424.

© 2021Ukwueze and Raheem; This is an Open Access article distributed under the terms of the Creative Commons Attribution License (http://creativecommons.org/licenses/by/4.0), which permits unrestricted use, distribution, and reproduction in any medium, provided the original work is properly cited.

Peer-review history:
The peer review history for this paper can be accessed here:
https://www.sdiarticle5.com/review-history/76085