

Asian Journal of Medical Principles and Clinical Practice

Volume 7, Issue 2, Page 408-414, 2024; Article no.AJMPCP.124327

Reproductive Outcomes in Two Nigerian Women with Septate Uterus: A Case Series and Literature Review

Chidinma Magnus Nwogu ^a, Ayodeji Kayode Adefemi ^b, Aloy Okechukwu Ugwu ^{c*}, Odoh Elizabeth Uchechukwu ^c, Daniel Bukunmi Fadeyi ^d and Awoniyi Adebayo ^c

a Kingswill Advanced Specialist Hospital, Lagos, Nigeria.
 b Lagos State University Teaching Hospital, Ikeja, Nigeria.
 c Lagos University Teaching Hospital, Idi-Araba, Nigeria.
 d 68 Nigerian Army Reference Hospital Yaba, Nigeria.

Authors' contributions

This work was carried out in collaboration among all authors. All authors read and approved the final manuscript.

Article Information

Open Peer Review History:

This journal follows the Advanced Open Peer Review policy. Identity of the Reviewers, Editor(s) and additional Reviewers, peer review comments, different versions of the manuscript, comments of the editors, etc are available here:

https://www.sdiarticle5.com/review-history/124327

Case Study

Received: 28/07/2024 Accepted: 30/09/2024 Published: 03/10/2024

ABSTRACT

Uterine factor infertility occurs either from a congenital absence of the uterus or a non-functioning uterus from natural or acquired causes or from congenital anomalies affecting any part of the uterus. There is strong positive correlation between septate uterus and adverse pregnancy

*Corresponding author: E-mail: okeyugwu92@gmail.com;

Cite as: Nwogu, Chidinma Magnus, Ayodeji Kayode Adefemi, Aloy Okechukwu Ugwu, Odoh Elizabeth Uchechukwu, Daniel Bukunmi Fadeyi, and Awoniyi Adebayo. 2024. "Reproductive Outcomes in Two Nigerian Women With Septate Uterus: A Case Series and Literature Review". Asian Journal of Medical Principles and Clinical Practice 7 (2):408-14. https://journalajmpcp.com/index.php/AJMPCP/article/view/249.

outcomes. This case series focuses on successful pregnancy and live birth following two incidental cases of non-diagnosed uterine septum managed successfully in a resource limited setting. Both patients although had age difference at diagnosis, their presentation were similar both having had histories of previous miscarriages, threatened miscarriage and preterm contractions in the index pregnancy.

Keywords: Septate uterus; live birth; preterm labour; miscarriage; 3D- ultrasonography.

1. INTRODUCTION

Mullerian duct anomalies are seen in 5.5% of the unselected population, in 8% amongst infertile women, and in 13.3% of those with miscarriages [1, 2].

There have been several attempts to classify these uterine anomalies in literature. However, classification most accepted system universally is the one by the American Society for Reproductive Medicine's (ASRM) which uses a descriptive terminology to classify anomalies (as "Mullerian agenesis, cervical agenesis, unicornuate uterus, uterus didelphys, bicornuate uterus, septate uterus, longitudinal vaginal septum, transverse vaginal septum, and [3]. other complex anomalies") Other classification systems are the ones by the European Society of Human Reproduction and Embryology (ESHRE), Acien's classification and Congenital Uterine Malformation by Experts.

Septate uterus is the commonest Müllerian anomalies [3,4]. It has been implicated in uterine factor infertility, severe dysmenorrhoea, recurrent miscarriages and preterm delivery [5].

Septate uterus can be diagnosed using hysterosalpingography or two-dimensional (2D) ultrasonography, with three-dimensional (3D) ultrasonography and or magnetic resonance Imaging (MRI) [3, 4]. It is very amenable to surgical correction either by using hysteroscopic metroplasty which is viewed as gold standards fertility gynaecologists laparoscopic or open transmyometrial repair. Other less popular mode of repair which is not currently advocated because of high risk of uterine rupture associated with it or other maternal morbidities includes Jones metroplasty Tompkins metroplasty which involves abdominal transfundal repair [5,6]. The low morbidity and simplicity of hysteroscopic metroplasty favours liberal intervention in women with septate uterus prior to assisted reproductive treatment (ART), or to prevent miscarriages and complications during labour [3,6].

However, notwithstanding the success associated with hysteroscopic metroplasty and pregnancy outcome, there is varied opinion in literature on whether surgery improves live birth rate [6].

While some authors found significance evidence on the use of metroplasty and improved live birth rate, others argued that other maternal clinical and demographic variables such as age, body mass index, medical comorbidities and reproductive history and non-uniformity on the indications for surgery may have been cofounders affecting fertility and pregnancy outcomes.

With the foregoing it is therefore imperative that the treatment of septate uterus is individualized. We therefore present two cases of septate uterus diagnosed incidentally in pregnancy and managed successfully.

2. CASE PRESENTATION

Case 1: A 26-yr old nulliparous lady with history of recurrent miscarriage. She was yet to see her menses after the third miscarriage which was 12 weeks ago. A serum pregnancy test done at presentation was positive and a transvaginal scan done showed a uterus with two separate endometrial cavities with a gestational sac in the right cavity and the left cavity was empty. Serial follow up scans showed a viable fetus which continued to advance in gestation in the right half of the endometrial cavity and a subtle indentation noticed on the fundal region of the uterus. Pregnancy was complicated by admissions on account of preterm contractions which was managed with Nifedipine, analgesics and intravenous fluids. She subsequently had emergency caesarean section at 36 weeks following spontaneous rupture of fetal membranes. She was delivered of a live female neonate weighing 2.8kg. The ovaries were grossly normal.

Findings at surgery showed an anterior miduterine septum with a fundal indentation which was excised and haemostasis secured. (Figure). Her puparium was uneventful. She elective caesarean section at 38 weeks Figs 11-spontaneously conceived again and had a repeat 13.

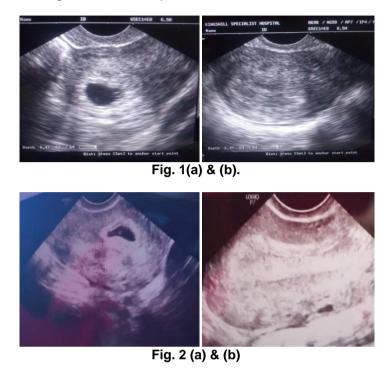

Fig. 1 & 2. Another Trans vaginal ultrasound scans showing right endometrial cavity containing gestational sac at 5 weeks (1a and 2a), and left empty endometrium (1b and 2b)

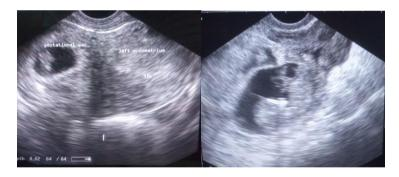

Fig. 3 (a) & (b). Transvaginal ultrasound scan at 7 weeks; transverse view with fetus in right endometrium and empty left endometrium (a) and lateral view (b)

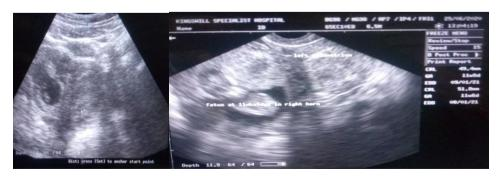

Fig. 4 (a) & (b). Pelvic scan at 11weeks showing fundal indentation (a), and TV scan at 11 weeks with fetus in right endometrium and empty left endometrium (b)

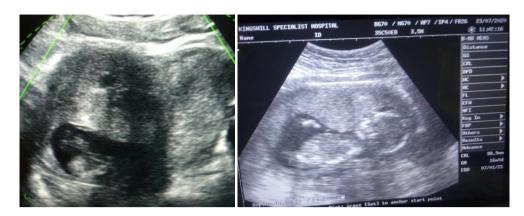

Fig. 5 & Fig. 6. Pelvic scans at 13weeks showing fetus in right half of uterus and fundal indentation (a) and at 16weeks showing placenta to be anterior (b)

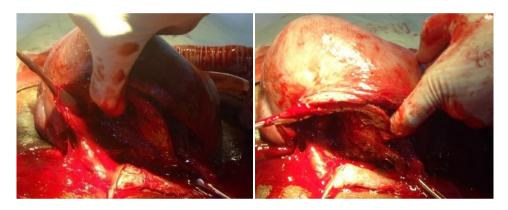

Fig. 7 (a) and (b). Operating finger probing the right endometrial cavity after fetus and placenta extraction (a) and probing the left cavity (b)

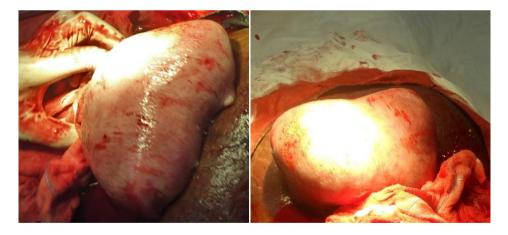

Fig. 8 (a) and (b). Fundal (a) and posterior (b) surface of uterus after delivary showing a subtle fundal indentation

Case 2: She was a 43-year-old with two previous miscarriages. She had presented for ante natal care with a third pregnancy at 8 weeks gestation. Just as with the prior miscarriages, index pregnancy was also conceived by intra-uterine insemination. A transvaginal ultrasound scan done at presentation showed two separate

endometrial cavities with the fetus in the left cavity and the right cavity empty. She had a threatened miscarriage at 9 and 13-weeks' gestation, which she was admitted and managed. Subsequent ultrasound scans showed same finding with progressive fetal development. A cervical cerclage was done at 15weeks. She

had another episode of threatened miscarriage at 19- and 23-weeks' gestation. She had preterm contractions at 31 and 35 weeks which was successfully averted. She had an elective caesarean section at 38 weeks with the delivery of a live male neonate weighing 3.4kg.

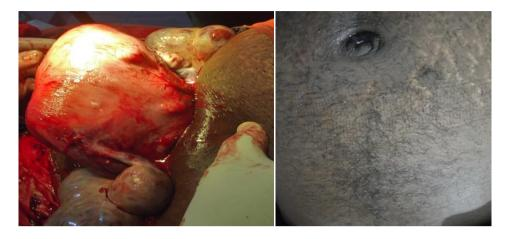

Fig. 9 &10. Ovaries seen after delivery (Fig 9) and abdomen showing significant hirsutism (Fig 10)

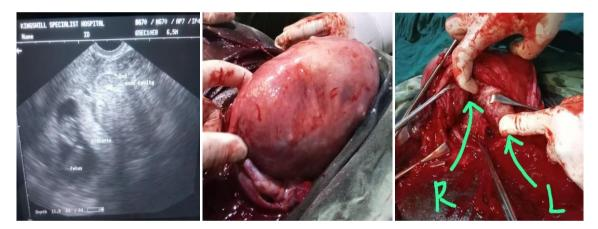

Fig. 11, 12 and 13. intrauterine gestation in the right endometrial cavity at 9 weeks, uterine fundus at delivery and operating fingers in the both half of the non-communicating endometrial cavities respectively

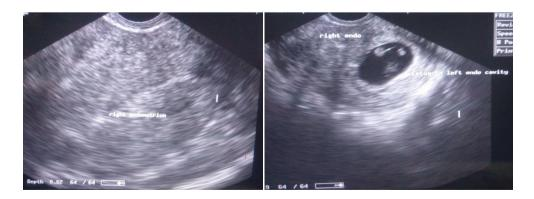

Fig. 14 & 15. Transvaginal scan at 8 weeks showing the right endometrium (Fig 14), and left endometrium containing fetus and an empty right endometrium (Fig 15)

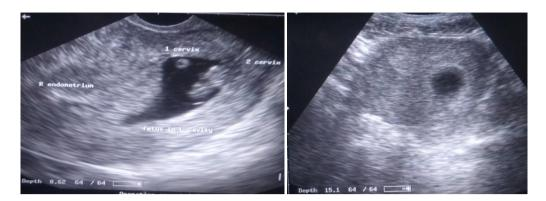

Fig. 16 & 17. Transvaginal scan at 8 weeks showing both endometrial cavities with fetus in the left cavity with a centrally located cervix and an eccentric lower segment of the right cavity not communicating with the central cervical canal (Fig 16). Pelvic scan at 8 weeks not revealing any obvious contour distortion (Fig. 17)

3. DISCUSSION

Uterine septum is the most common type of structural uterine anomaly (34%-48%) [6,7]. It is also the most frequently encountered Mullerian defect in the presence of recurrent pregnancy loss, with an incidence of 5.5% [1]. The persistence of the partitioning from a defective fusion of paramesonephric ducts embryogenesis is the basis for uterine septum. It is known to be responsible for reproductive such as miscarriages, failures recurrent pregnancy loss of the first and second trimester, intrauterine growth restriction, and abnormal fetal presentation. It is largely asymptomatic making the true prevalence difficult to ascertain [7].

Just as other congenital uterine anomalies, it is more likely to be associated with reduced fecundity, reduced live birth rate, increased abortions, preterm birth, low birth weight, fetal malpresentation, uterine rupture, caesarean delivery and perinatal mortality [7]. It also leads to a reduction in pregnancy rate and increases the abortion rate after assisted conception [4]. The extent of septal division does not correlate with symptomatology for reasons unknown as the septum has been shown sonographically to stretch during pregnancy [4]. The two cases presented has history of miscarriages and preterm contractions.

Although these patients had histories of miscarriages and benefited from septal resection during caesarean section, incidental finding of uterine septae may not necessarily be an indication for surgery as it has been shown in some studies that surgery may not improve pregnancy outcome [8]. However, when there is

associated adverse events such as miscarriages or infertility, hysteroscopic resection may be an option.

During surgical treatment for symptomatic cases, optimal treatment entails resection of at least 90 percent of the uterine septum [8]. Post resection, hysterosalpingogram or either 2 or 3D dimensional ultrasound scan is usually scheduled two months later to determine the extent of the resection. Septal remnant of up to 1cm is an indication for a repeat surgery [9]. Following successful surgical repair, patients are advised to attempt conception from 2-3 months.

4. CONCLUSION

Non-uterine factors should be excluded in the setting of primary infertility. Prognosis of pregnancy can be favourable even amongst the previously symptomatic patient.

DISCLAIMER (ARTIFICIAL INTELLIGENCE)

We hereby declare that no generative Al technologies such as Large Language Models (ChatGPT, COPILOT, etc.) and text-to-image generators have been used during writing or editing of manuscripts.

CONSENT

A written consent was obtained from the patient for this case report.

ETHICAL APPROVAL

As per international standards or university standards written ethical Approval has been collected and preserved by the author(s).

COMPETING INTERESTS

Authors have declared that no competing interests exist.

REFERENCES

- 1. Ghi Τ, Musso F, Maroni E, Youssef A, Savelli L, Farina A, et al. pregnancy outcome in women with incidental diagnosis septate of scan. uterus first trimester at Human Reproduction 2012;27(9):2671-
 - Available:https://academic.oup.com/humre p/article/27/9/2671/626478 [Accessed on 2023 Sep 7]
- Jiang Y, Wang L, Wang B, et al. Reproductive outcomes of natural pregnancy after hysteroscopic septum resection in patients with a septate uterus: a systematic review and meta-analysis. Am J Obstet Gynecol MFM. 2023;5: 100762.
- Valle RF, Ekpo GE. Hysteroscopic metroplasty for the septate uterus: Review and meta-analysis. J Minim Invasive Gynecol. 2013;20:22.
- Ajah L, Okezie O, Ugwu E, Adiri C, Umeh U. Case report on septate uterus: An incidental finding in a multiparous woman who had an emergency cesarean section.

- Journal of Basic and Clinical Reproductive Sciences. 2014;3(1):74.
- Carrera M, Pérez Millan F, Alcázar JL, et al. Effect of Hysteroscopic Metroplasty on Reproductive Outcomes in Women with Septate Uterus: Systematic Review and Meta-Analysis. J Minim Invasive Gynecol 2022; 29:465.
- Chang Y, Shen M, Wang S, Guo Z, Duan H. Reproductive outcomes and risk factors of women with septate uterus after hysteroscopic metroplasty. Front Endocrinol (Lausanne). 2023;14:1063774. DOI: 10.3389/fendo.2023.1063774. PMID: 37361532; PMCID: PMC10285310
- 7. Martinez-Peñuela CRE, Zabaleta J, Campo G, Elizalde FJ, Pérez B. A Successful Pregnancy Outcome in a Complete Septate Uterus. J Reprod Med Gynecol Obstet. 2019:4:025.
- 8. Rikken JFW, Kowalik CR, Emanuel MH, et al. Septum resection versus expectant management in women with a septate uterus: An international multicentre openlabel randomized controlled trial. Hum Reprod. 2021;36:1260.
- Miller CM, Shenoy CC, Khan Z. Three degrees of separation: complete uterine and cervical septa. Fertil Steril. 2021;116 (3):915-916.

DOI: 10.1016/j.fertnstert.2021.04.027Epub 2021 May 18. PMID: 34016433

Disclaimer/Publisher's Note: The statements, opinions and data contained in all publications are solely those of the individual author(s) and contributor(s) and not of the publisher and/or the editor(s). This publisher and/or the editor(s) disclaim responsibility for any injury to people or property resulting from any ideas, methods, instructions or products referred to in the content.

© Copyright (2024): Author(s). The licensee is the journal publisher. This is an Open Access article distributed under the terms of the Creative Commons Attribution License (http://creativecommons.org/licenses/by/4.0), which permits unrestricted use, distribution, and reproduction in any medium, provided the original work is properly cited.

Peer-review history:

The peer review history for this paper can be accessed here: https://www.sdiarticle5.com/review-history/124327